

# Dental History

---

- *Most recent dental exam:*  
*1-Aug-1994*
- *Most recent dental treatment:*  
*16-Feb-1994*
- *Most recent dental X-Ray:*  
*31-Jan-1994*
- *Teeth are cleaned:*  
*6 mo.*
- *Significant event:*  
*Check-up*

242



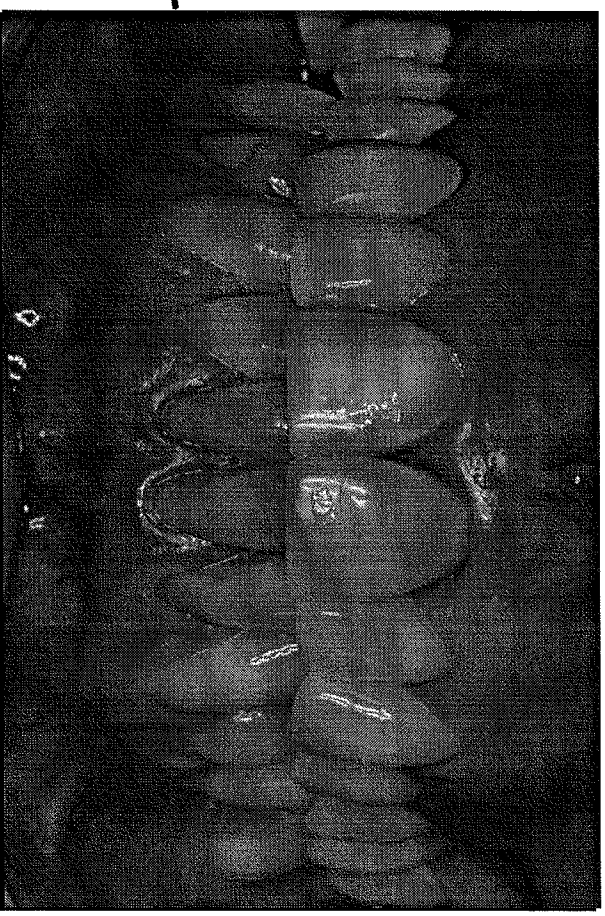

Retracted MIP

Fig. 14

# Diagnostic Opinion: PERIODONTAL

---



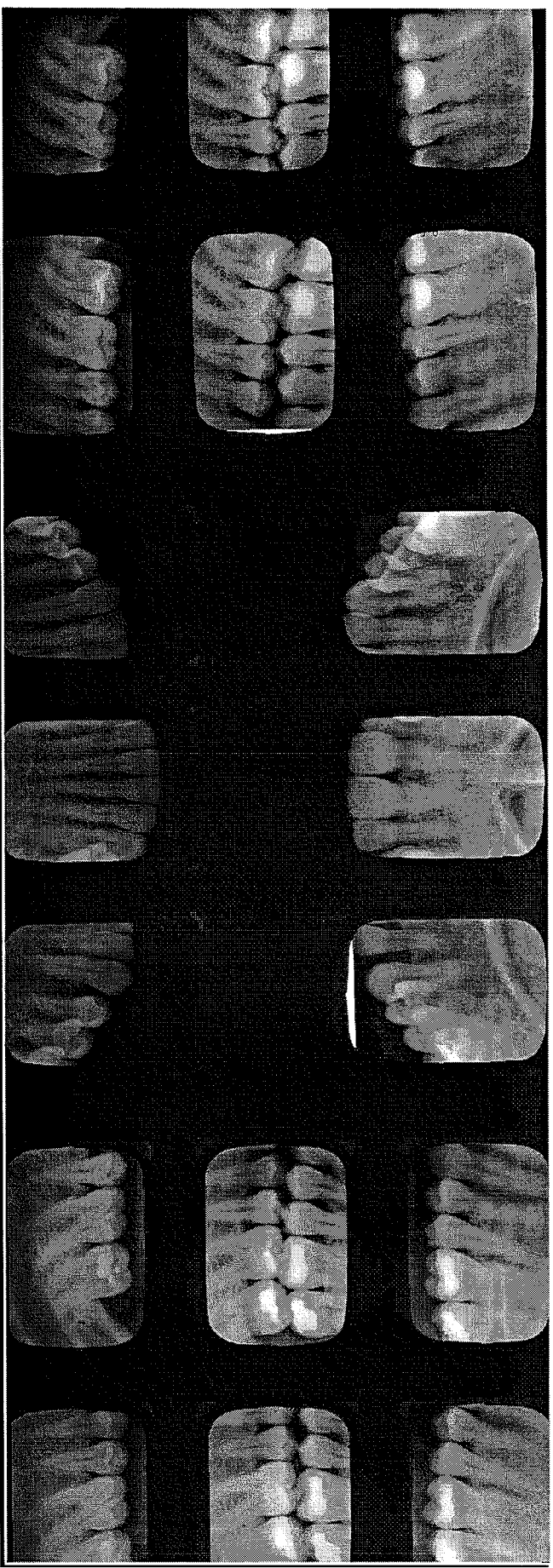

244

Full-Mouth Radiographs

Fig. 15

# Diagnostic Opinion: PERIODONTAL

---



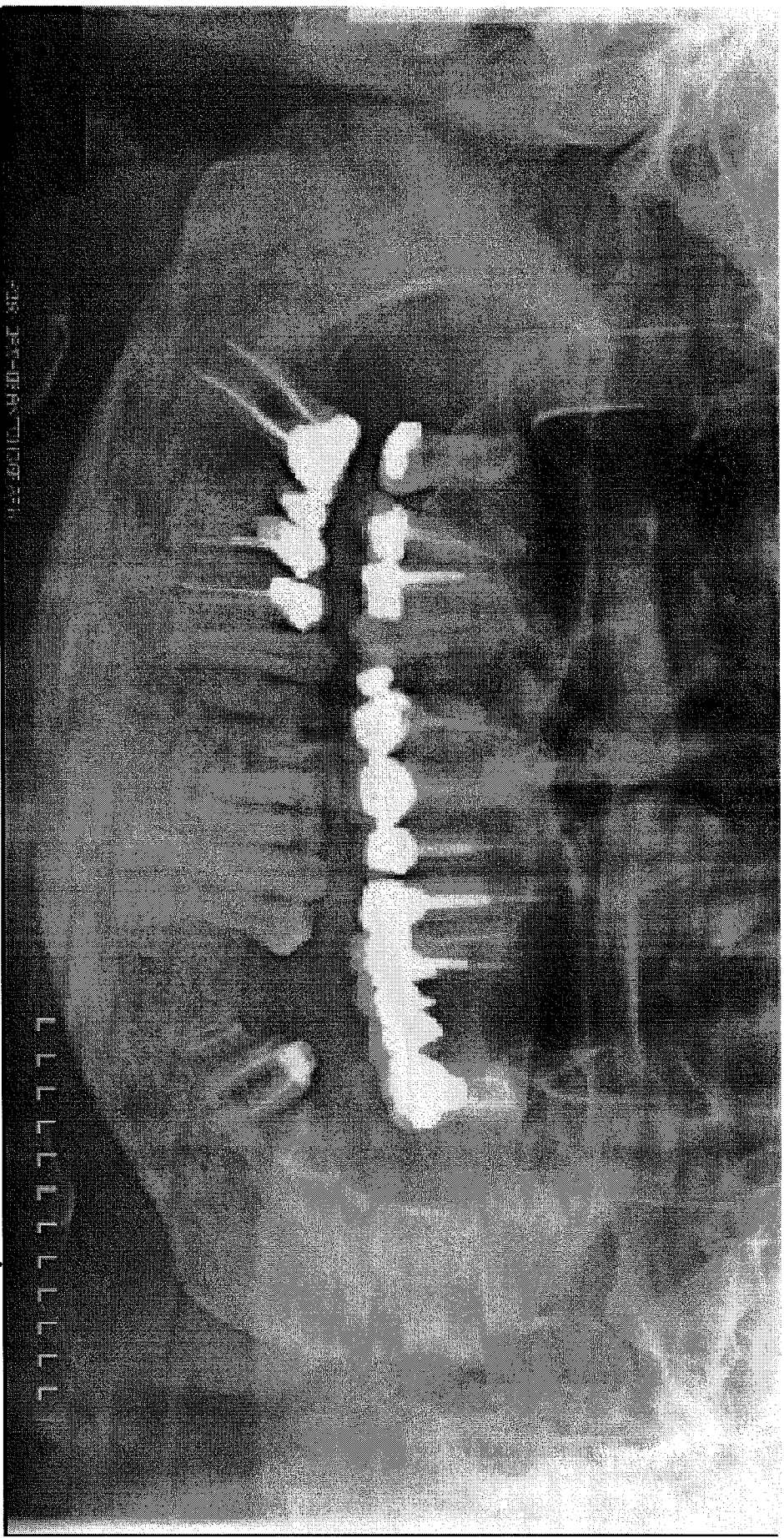

Panoramic Radiograph

Fig. 16

246

# Diagnostic Opinion: PERIODONTAL

---

☐ Gingivitis (AAP1)    ☒ Mild (AAPII)    ☐ Moderate (AAPIII)    ☐ Severe (AAPIV)

Modified by:

Attachment Loss / Chronic Periodontitis (bone loss):

☐ Site Specific Bone Loss:  
☒ Horizontal Bone Loss: 2-15, 18-31

☐ Aggressive Periodontitis:

☐ Secondary Occlusal Traumatism:

— 252

☐ Apical Root Resorption:

☐ Abrasion:

☐ Recession:

Fig. 17

# Diagnostic Opinion: PERIODONTAL

**RISK ASSESSMENT:**

254



Low



Moderate

High

Generalized Prognosis:



Good



Fair



Poor



Hopeless

Specific Prognosis:



Good: 2-15, 18-31



Fair:



Poor:



Hopeless:

Fig. 18

256

## Risk Assessment for Jane Doe

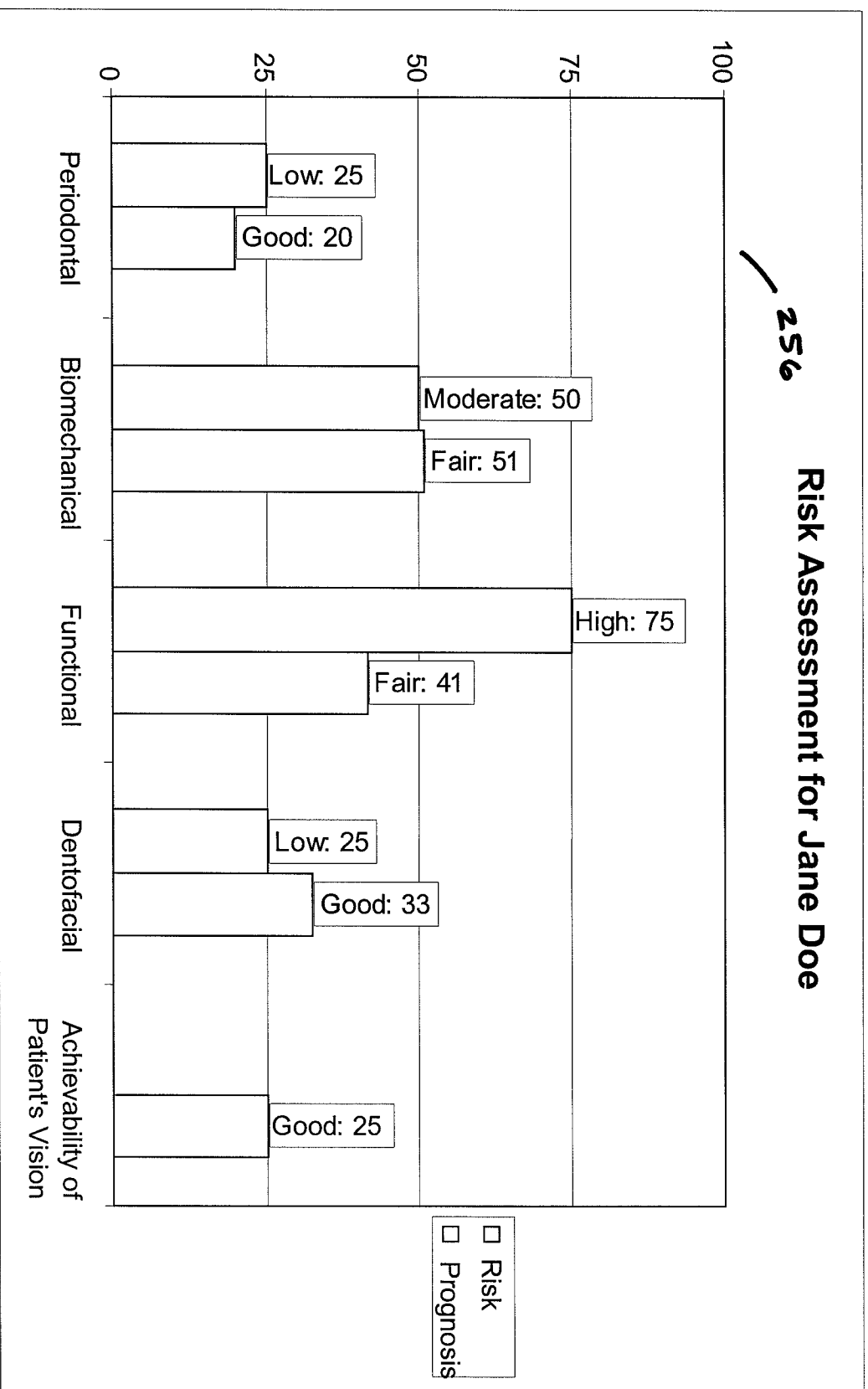

Fig. 19